



## UvA-DARE (Digital Academic Repository)

### Imaging of serotonin transporters with [123I]FP-CIT SPECT in the human hypothalamus

Borgers, A.J.; Alkemade, A.; van de Giessen, E.M.; Drent, M.L.; Booij, J.; Bisschop, P.H.; Fliers, E.

**DOI**

[10.1186/2191-219X-1-34](https://doi.org/10.1186/2191-219X-1-34)

**Publication date**

2013

**Document Version**

Final published version

**Published in**

EJNMMI Research

[Link to publication](#)

**Citation for published version (APA):**

Borgers, A. J., Alkemade, A., van de Giessen, E. M., Drent, M. L., Booij, J., Bisschop, P. H., & Fliers, E. (2013). Imaging of serotonin transporters with [123I]FP-CIT SPECT in the human hypothalamus. *EJNMMI Research*, 3, 34. Article 34. <https://doi.org/10.1186/2191-219X-1-34>

**General rights**

It is not permitted to download or to forward/distribute the text or part of it without the consent of the author(s) and/or copyright holder(s), other than for strictly personal, individual use, unless the work is under an open content license (like Creative Commons).

**Disclaimer/Complaints regulations**

If you believe that digital publication of certain material infringes any of your rights or (privacy) interests, please let the Library know, stating your reasons. In case of a legitimate complaint, the Library will make the material inaccessible and/or remove it from the website. Please Ask the Library: <https://uba.uva.nl/en/contact>, or a letter to: Library of the University of Amsterdam, Secretariat, P.O. Box 19185, 1000 GD Amsterdam, The Netherlands. You will be contacted as soon as possible.  
*UvA-DARE is a service provided by the library of the University of Amsterdam (<https://dare.uva.nl>)*

ORIGINAL RESEARCH

Open Access

# Imaging of serotonin transporters with [ $^{123}$ I]FP-CIT SPECT in the human hypothalamus

Anke J Borgers<sup>1\*</sup>, Anneke Alkemade<sup>1</sup>, Elsmarieke M Van de Giessen<sup>2</sup>, Madeleine L Drent<sup>3</sup>, Jan Booij<sup>2</sup>, Peter H Bisschop<sup>1</sup> and Eric Fliers<sup>1</sup>

## Abstract

**Background:** Serotonergic neurons in the rodent hypothalamus are implicated in key neuroendocrine and metabolic functions, including circadian rhythmicity. However, the assessment of the serotonergic system in the human hypothalamus *in vivo* is difficult as delineation of the hypothalamus is cumbersome with conventional region-of-interest analysis. In the present study, we aimed to develop a method to visualize serotonin transporters (SERT) in the hypothalamus. Additionally, we tested the hypothesis that hypothalamic SERT binding ratios are different between patients with hypothalamic impairment (HI), pituitary insufficiency (PI), and control subjects (C).

**Methods:** SERT availability was determined in 17 subjects (6 HI, 5 PI, and 6 healthy controls), 2 h after injection of [ $^{123}$ I]-*N*- $\omega$ -fluoropropyl-2 $\beta$ -carboxymethoxy-3 $\beta$ -(4-iodophenyl) nortropine ([ $^{123}$ I]FP-CIT), using single-photon emission computed tomography (performed on a brain-dedicated system) fused with individual magnetic resonance imaging (MRI) scans of the brain. The hypothalamus (representing specific SERT binding) and cerebellum (representing nonspecific binding) were manually delineated on each MRI to assess [ $^{123}$ I]FP-CIT binding and specific-to-nonspecific binding ratios.

**Results:** In each healthy subject, [ $^{123}$ I]FP-CIT binding was higher in the hypothalamus than in the cerebellum, and the mean hypothalamic binding ratio of SERT was  $0.29 \pm 0.23$ . We found no difference in hypothalamic binding ratios between HI, PI, and control subjects (HI  $0.16 \pm 0.24$ , PI  $0.45 \pm 0.39$ , C  $0.29 \pm 0.23$ , *p* value 0.281).

**Conclusions:** We were able to demonstrate SERT binding in the human hypothalamus *in vivo*. However, we did not find altered hypothalamic SERT binding in patients with hypothalamic impairment.

**Trial registration:** Netherlands Trial Register: NTR2520

**Keywords:** Serotonin transporter imaging, [ $^{123}$ I]FP-CIT, SPECT, Human, Pituitary insufficiency, Hypothalamus, SERT

## Background

The human hypothalamus is a small brain structure of only 4 ml in the diencephalon that directs a multitude of important functions in the body, including pituitary hormone release, diurnal rhythmicity, energy homeostasis, and autonomic regulation [1]. The serotonergic system is one of the key regulators of these functions [2-6]. Animal studies showed that numerous hypothalamic areas receive axon collaterals from serotonergic perikarya located in the midbrain [7,8]. Hypothalamic microinjection

of serotonergic agents into brain-cannulated rats produces potent and selective effects on feeding patterns and food choice [9]. Moreover, serotonergic stimulation of selected hypothalamic areas in rodents affects energy metabolism [10], circadian rhythmicity [11], and cardiovascular responses [4]. By inference, dysfunction of the serotonergic system is likely to be one of the determinants of symptoms in patients with hypothalamic dysfunction such as obesity, disturbed sleep, and drowsiness [12-14].

Imaging of serotonin transporters (SERT) with single-photon emission computed tomography (SPECT) or positron emission tomography (PET) provides an important opportunity to study the serotonergic system *in vivo*. SERT are expressed exclusively in the membrane of serotonergic neurons and regulate intrasynaptic neurotransmitter

\* Correspondence: ankeborgers@gmail.com

<sup>1</sup>Department of Endocrinology and Metabolism, Academic Medical Centre, University of Amsterdam, Meibergdreef 9, Room F5-168, Amsterdam 1105 AZ, The Netherlands

Full list of author information is available at the end of the article

levels. The concentration of transporters is assumed to reflect the homeostatic tone of neurotransmitter systems [15]. Several studies have investigated SERT *in vivo* in the diencephalon in humans [16-19], providing strong evidence for expression of SERT in the human diencephalon. However, the expression of SERT in the hypothalamus was poorly defined as spatial resolution of nuclear imaging techniques is limited, and delineation of a structure as small and heterogeneous as the hypothalamus is cumbersome with conventional region-of-interest (ROI) analysis [20]. To our knowledge, only one study demonstrated hypothalamic SERT binding using PET and [<sup>11</sup>C]DASB, although the delineation of the hypothalamus was not strictly defined [21].

The aim of this study was to evaluate whether SERT binding can be demonstrated in the human hypothalamus *in vivo* using SPECT imaging and <sup>123</sup>I-*N*-ω-fluoropropyl-2β-carboxymethoxy-3β-(4-iodophenyl)nortropane ([<sup>123</sup>I]FP-CIT). For this purpose, we combined conventional magnetic resonance imaging (MRI) for anatomical reference with SPECT imaging of the SERT with [<sup>123</sup>I]FP-CIT using a brain-dedicated system [22,23]. This radiotracer is approved to visualize and quantify dopamine transporters as early as 3 h after injection [24], but more recent studies showed its capacity to assess specific binding to extrastriatal SERT as well. For instance, in rats, [<sup>123</sup>I]FP-CIT binding in the hypothalamus could be blocked as well as displaced by a selective serotonin reuptake inhibitor [25,26]. MDMA (a selective neurotoxic drug for serotonin neurons) was able to reduce hypothalamic binding of β-CIT (a radiotracer pharmacologically comparable to [<sup>123</sup>I]FP-CIT) in rats and monkeys [27]. In nonhuman primates, [<sup>11</sup>C]FP-CIT binding in the diencephalon was displaced by β-CIT. In humans, [<sup>123</sup>I]FP-CIT binding in the midbrain and diencephalon could be blocked by a selective serotonin reuptake inhibitor [22]. In addition, in an autoradiographic study of the postmortem human brain, [<sup>125</sup>I]β-CIT binding in the thalamus, hypothalamus, and midbrain, with the exception of the substantia nigra, could be completely displaced by addition of the selective serotonin reuptake inhibitor citalopram, indicating that binding in these areas is almost exclusive to SERT and not to dopamine transporters [28]. The capacity to assess specific binding to extrastriatal SERT in humans is optimal between 2 and 3 h after injection [23,29].

As a next step, we investigated if hypothalamic specific-to-nonspecific [<sup>123</sup>I]FP-CIT binding ratios are impaired in patients treated for a large sellar tumor giving rise to visual field defects. These tumors are highly suspect for giving rise to hypothalamic impairment by various factors including direct tumor invasion or involvement, trauma related to surgery, and radiation [30]. As these patients suffer from pituitary insufficiency, we included a third group with pituitary insufficiency without a history of

visual field defects, radiotherapy, and surgery to correct for potential confounding by endocrine factors.

## Methods

### Subjects

Six healthy control subjects were included in the present study. Exclusion criteria were age below 18 or above 65 years; the use of medication interfering with serotonin or dopamine metabolism (e.g., psychotropic medication like SSRIs or other antidepressants); lifetime ecstasy, amphetamine, or cocaine use; intravenous drug abuse as measured by self-report; participation in another study associated with exposure to ionizing radiation during the last 12 months; pregnancy; and the presence of any contraindication for MRI. All subjects completed the Beck Depression Inventory, the Mini-Mental State Examination, the Symptoms Checklist, and Snaitth-Hamilton Pleasure Scale before inclusion to exclude subjects with severe neuropsychiatric problems.

Furthermore, eligible patients with clinical suspicion of hypothalamic impairment and patients with pituitary insufficiency, i.e., at least one impaired anterior pituitary hormonal axis, were recruited from the outpatient clinic of the Department of Endocrinology and Metabolism of the Academic Medical Centre and the Department of Endocrinology of the VU Medical Centre. All patients were seen on a regular basis by an internist-endocrinologist for clinical and biochemical evaluation. They received conventional hormone replacement therapy consisting of L-thyroxine, hydrocortisone, testosterone, recombinant human growth hormone, and/or vasopressin analogues when indicated. Exclusion criteria were identical to those for healthy control subjects.

We selected three groups that were carefully matched for age and gender: (1) six healthy control subjects (C); (2) six subjects with probable hypothalamic impairment (HI), defined as having a history of surgery in the sellar region, cranial radiotherapy, as well as compression of the optic chiasm; and (3) five subjects with pituitary insufficiency (PI), without a history of cranial surgery, radiotherapy, or compression of the optic chiasm. The HI group consisted of subjects treated for non-functioning macroadenoma ( $n = 3$ ), craniopharyngioma ( $n = 1$ ), growth hormone (GH)-producing macroadenoma ( $n = 1$ ), or dysgerminoma ( $n = 1$ ). All subjects with HI were adrenocorticotropic hormone (ACTH)-, thyroid-stimulating hormone (TSH)-, and luteinizing hormone/follicle-stimulating hormone (LH/FSH)-deficient;  $n = 5$  had GH deficiency, and  $n = 2$  had antidiuretic hormone (ADH) deficiency. In the PI group,  $n = 3$  subjects had Sheehan syndrome, and  $n = 2$  subjects had pituitary apoplexy. All subjects with PI were ACTH-, GH-, and LH/FSH-deficient, and  $n = 4$  were TSH-deficient. As expected, the three groups were comparable with respect to age, sex, and body mass index

(Table 1). Written informed consent was obtained from all subjects, and the study was approved by the Medical Ethical Committee of the Academic Medical Centre from the University of Amsterdam and performed in accordance with the Declaration of Helsinki.

#### <sup>123</sup>I]FP-CIT brain SPECT imaging

Subjects were examined using SPECT with the ligand [<sup>123</sup>I]FP-CIT, which has a high affinity for the dopamine transporter and somewhat lower affinity for the SERT. Radiosynthesis of [<sup>123</sup>I]FP-CIT was performed as described earlier [31]. To block the uptake of free radioactive iodide in the thyroid, each subject received 300 mg of potassium iodide in the 24 h before the SPECT imaging. Acquisition of the SPECT images took place at 2 h after an intravenous bolus injection of approximately 115 MBq [<sup>123</sup>I]FP-CIT (range, 110 to 120 MBq). They were performed using a 12-detector single-slice brain-dedicated scanner (Neurofocus 810, which is an upgrade of the Strichmann Medical Equipment, Cleveland, OH, USA) with a full-width at half-maximum resolution of approximately 6.5 mm throughout the 20-cm field of view. Subjects were positioned with their head parallel to the orbitomeatal line to acquire axial slices parallel and upward from this line to the vertex in 5-mm steps. The energy window was set at 135 to 190 keV. Attenuation correction of all images was performed as described earlier [32], and all images were reconstructed in three-dimensional (3-D) mode.

#### MRI

For anatomical reference, a T1-weighted 3-D MRI scan was acquired from each individual using a 3-T Philips Intera scanner (Philips Healthcare, Best, The Netherlands) with a standard head coil.

#### Image analysis

To analyze the brain SPECT images, we defined ROIs for the hypothalamus and cerebellar cortex (excluding the

vermis) in each participant. These unique ROIs were manually drawn by experienced researchers in the field of the hypothalamus (AA and EF) on each individual T1-weighted 3-D MRI scan using in-house-developed software [33]. AA and EF were blinded to the clinical data. Using the same software, SPECT scans of the subjects were manually matched with their individual T1-weighted 3-D MRI scan. In the first step, the individual MRI scan was reoriented towards the anterior-posterior commissure line. Second, the individual SPECT data were overlaid onto the individual MRI and manually matched in all three (*x, y, z*) planes. Finally, the mean amounts of radioactivity/voxel were determined for each ROI. Activity in the cerebellar cortex (excluding the vermis) was assumed to represent nonspecific binding. The specific-to-nonspecific binding ratios were calculated as follows: (Binding in hypothalamus – Nonspecific binding in the cerebellar cortex) / Nonspecific binding in the cerebellar cortex [34,35].

#### Delineation of the hypothalamus on MRI

We delineated the hypothalamus as visualized schematically in Figure 1, using anatomical landmarks wherever possible. Rostral border: lamina terminalis, where the optic chiasm attaches to the mediobasal hypothalamus. Lateral border: as indicated in Figures 1 and 2. Dorsal border: septum verum. We included the area of the bed nucleus of the stria terminalis and the lateral septum. At a more caudal level (Figure 1B), we used the sulcus hypothalamicus as dorsal border. Caudal border: we included the mammillary bodies as the most caudal hypothalamic structures.

#### Sample size calculation

In a previous study by Booij et al., [<sup>123</sup>I]FP-CIT binding ratios to SERT in the diencephalon of healthy subjects were  $0.51 \pm 0.17$  [22]. Blocking of SERT in the diencephalon by paroxetine (a selective serotonin reuptake inhibitor) decreases this binding ratio to  $0.17 \pm 0.15$ . As no

**Table 1 Clinical characteristics**

	HI <i>n</i> = 6	PI <i>n</i> = 5	Control subjects <i>n</i> = 6	<i>p</i> value
Age (year)	51.0 ± 6.0	53.8 ± 6.1	49.7 ± 7.4	0.590
Male/female ( <i>n</i> )	2/4	2/3	2/4	0.966
Body mass index, kg/(height) <sup>2</sup>	32.7 ± 10.1	29.3 ± 5.5	26.6 ± 2.0	0.333
ACTH deficiency, <i>n</i> (%)	6 (100)	5 (100)	0 (0)	
GH deficiency, <i>n</i> (%)	5 (83.3)	5 (100)	0 (0)	
TSH deficiency, <i>n</i> (%)	6 (100)	4 (80)	0 (0)	
LH/FSH deficiency, <i>n</i> (%)	6 (100)	5 (100)	0 (0)	
ADH deficiency, <i>n</i> (%)	2 (33.3)	0	0 (0)	

HI, patients with probable hypothalamic impairment, defined as having a history of surgery in the sellar region, cranial radiotherapy, and compression of the optic chiasm; PI, subjects with pituitary insufficiency but without a history of cranial surgery, radiotherapy, or compression of the optic chiasm.

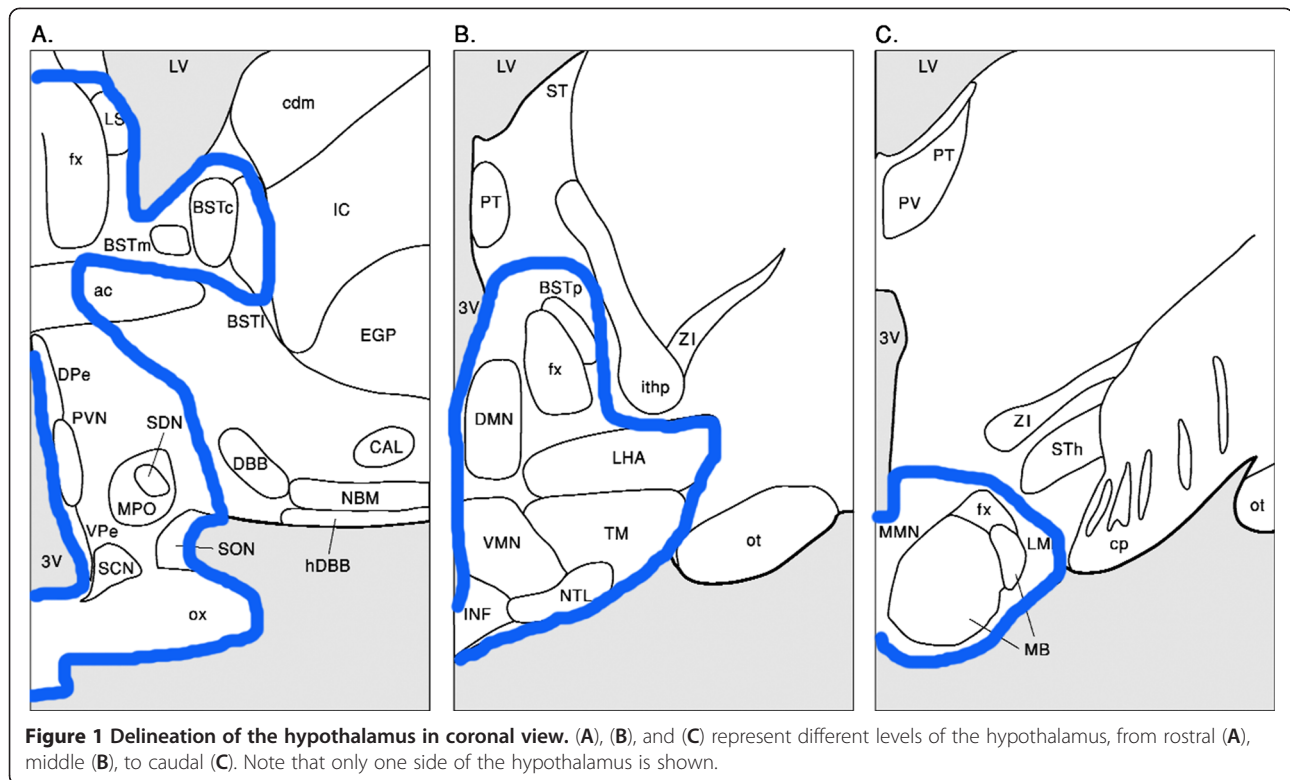

preliminary data were available regarding the effect of HI on serotonergic neurotransmission in the hypothalamus, we used these values to calculate our sample size, assuming that healthy controls will have a binding ratio of [<sup>123</sup>I]FP-CIT to SERT in the diencephalon of  $0.51 \pm 0.17$ , that HI patients will have a binding ratio of  $0.17 \pm 0.15$ , and that PI patients will have a binding ratio of  $0.34 \pm 0.16$ . To detect a difference between the three groups (hypothalamic impairment vs. pituitary insufficiency without hypothalamic impairment vs. healthy controls) with significance level  $\alpha = 0.05$ , power = 80%, variance of means = 0.019, and a common standard deviation = 0.16, we needed six subjects per group (used

software: nQuery Advisor 7.0, 1995–2007, developed by Janet D. Elashoff).

#### Statistics

Statistical analysis was done using PASW Statistics for Windows, version 19.0 (SPSS Inc. Chicago, IL, USA). Numerical variables were presented as mean  $\pm$  SD and categorical variables as counts (percentages). Interobserver variability in the hypothalamic specific-to-nonspecific binding ratios was assessed using intraclass correlation coefficient (ICC). Differences between the three groups were tested with one-way ANOVA or chi-square test where



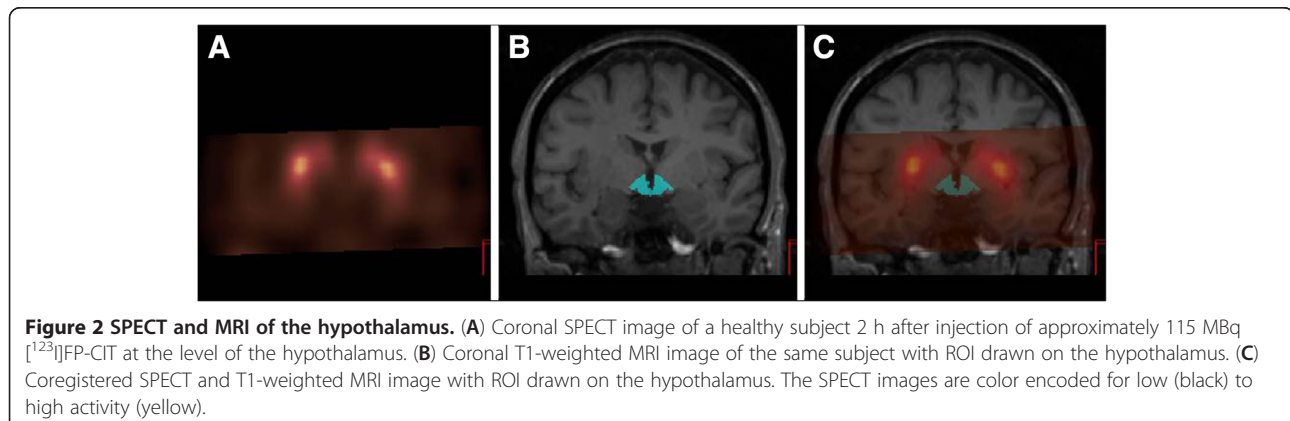

appropriate. A two-sided  $p$  value  $<0.05$  was considered as statistically significant.

## Results

### SPECT measures of SERT in the hypothalamus in healthy control subjects

In each healthy control subject, [ $^{123}\text{I}$ ]FP-CIT binding was higher in the hypothalamus than in the cerebellum, and the mean hypothalamic binding ratio of SERT was  $0.29 \pm 0.23$ . We found no difference in the hypothalamic binding ratios of SERT between HI, PI, and control subjects (HI  $0.16 \pm 0.24$ , PI  $0.45 \pm 0.39$ , C  $0.29 \pm 0.23$ ,  $p$  value 0.281). Of note, there was a very good interobserver agreement between the two independent observers (ICC 0.951, 95% confidence interval (CI) 0.872 to 0.982).

## Discussion

This study is the first to demonstrate *in vivo* SERT binding in the human hypothalamus using [ $^{123}\text{I}$ ]FP-CIT SPECT. We were able to demonstrate hypothalamic SERT binding by fusing SPECT scans with individual conventional MRIs. Previous SPECT studies have reported SERT binding in the human thalamus/hypothalamus region, hypothalamic/midbrain area, or diencephalon [18,22,36], and one study examined human hypothalamic SERT binding using PET imaging and [ $^{11}\text{C}$ ]DASB [21]. However, the delineation of the hypothalamus in those studies was not as precise as in our present method. We used 3T-MRI for anatomical reference to manually draw unique templates of each hypothalamus. The technique used overcomes the lack of anatomical reference on SPECT images, which has often been a methodological limitation. Moreover, two experts with extensive knowledge on the neuroanatomy of the human hypothalamus delineated the hypothalamus with a very good interobserver agreement. This is an important aspect as the exact borders of the hypothalamus are not a matter of clear-cut certainty [37,38], and the distribution of important cell types is not necessarily limited by classical hypothalamic neuroanatomical landmarks as visualized by Nissl staining.

The mean hypothalamic SERT binding ratio of the present study appeared to be lower than previously reported in the diencephalon [23], possibly related to a more precise delineation of the target area in the present study and to age differences. Central SERT availability declines with physiological aging [39], and our study included subjects older than those in the study by Koopman et al. [23]. Of note, the binding ratio in the group of control subjects, as well as in the HI group, is significantly above 0 (one-sample  $t$  test:  $t = 3.09$ ,  $p = 0.027$ ), and the variability in binding ratio is in line with that reported by Kupers et al. [21].

We observed a relatively large interindividual variation in SERT binding potential. This is in line with previous observations of SERT in the midbrain and diencephalon areas [21,23,40,41]. We cannot rule out having systematically underestimated the binding ratio as the cerebellum contains small amounts of SERT and due to partial volume effects [42,43]. Using the cerebellum to correct for nonspecific binding, this underestimation is expected to be 7% at most [44].

Contrary to our hypothesis, we were unable to demonstrate differences in hypothalamic SERT binding ratios between HI, PI, and control subjects, suggesting that hypothalamic serotonergic neurotransmission is not severely affected in patients suspect for hypothalamic impairment. This is remarkable as serotonin plays a very important role in the hypothalamus [2-6], which is supported by immunohistochemical studies in animals [2,45,46] and humans [47] showing strong SERT immunoreactivity in the hypothalamus. Moreover, patients treated for a sellar tumor giving rise to compression of the optic chiasm often continue to experience some physical and mental impairment despite proper endocrine substitution therapy [48-54]. Interestingly, their impairments show many similarities with the diverse functions of the hypothalamus and the serotonergic system.

In some, but not all, subjects with HI, we were able to identify anatomic hypothalamic abnormalities on the MRI scans. This did not preclude precise delineation, given the excellent interobserver agreement between the two independent observers (ICC for the HI group 0.943, 95% CI 0.567 to 0.992).

However, several limitations of our study should be mentioned. First, subjects having HI and PI are not readily available as their disease is a relatively rare condition [55]. We managed to include six patients with HI, in line with our power calculation, and matched each of them with six age- and gender-matched controls and five subjects with PI. Moreover, the power calculation was based on the effect of blocking agents on SERT availability. With our current results, the power of the study is low. We cannot exclude that the effect of hypothalamic impairment is more subtle and therefore not detectable with the current design. Furthermore, a straightforward clinical definition of HI is lacking. Subjects in the HI group were selected on the basis of a history of cranial radiation therapy, cranial surgery, and expanding tumor of the sellar region. Unfortunately, conclusive proof of hypothalamic impairment is difficult to establish as the functions of the hypothalamus are highly diverse, and validated clinical tests or imaging modalities to assess the integrity of hypothalamic function are lacking. Therefore, it is possible that some of our HI patients have only minor hypothalamic impairment which may mitigate overt serotonergic dysfunction.

## Conclusions

We were able to demonstrate SERT binding in the human hypothalamus *in vivo*. This technique will allow functional studies on hypothalamic SERT in various pathologies. In particular, our technique might be of interest for future studies on mood disorders and food intake regulation, given the importance of the serotonergic system and hypothalamus in these processes. We did not find altered specific-to-nonspecific [<sup>123</sup>I]FP-CIT binding ratios in patients treated for a large sellar tumor giving rise to visual field defects, although a number of methodological issues preclude a definitive conclusion.

## Competing interests

JB is a consultant at GE Healthcare. The other authors declare that they have no competing interests.

## Authors' contributions

All authors contributed substantially to the scientific process leading to this manuscript. Authors AA, AJB, EF, JB, and PHB contributed to the concept and design of the study. AJB and EMG acquired data on the subjects. AA, AJB, and EF analyzed the data. AJB drafted the manuscript, which was revised by EF and PHB. AA, EMG, JB, and MLD critically contributed to the manuscript. All authors read and approved the final manuscript.

## Acknowledgments

We wish to acknowledge Martine van Vessem-Timmermans, Anne Klomp, and Marieke Schouw for their excellent technical assistance. AA received a VENI grant of the Netherlands Organization for Health Research and Development (grant no. 916.86.020).

## Author details

<sup>1</sup>Department of Endocrinology and Metabolism, Academic Medical Centre, University of Amsterdam, Meibergdreef 9, Room F5-168, Amsterdam 1105 AZ, The Netherlands. <sup>2</sup>Department of Nuclear Medicine, Academic Medical Centre, University of Amsterdam, Amsterdam, The Netherlands. <sup>3</sup>Department of Internal Medicine, Section of Endocrinology, Neuroscience Campus Amsterdam, VU University Medical Centre, Amsterdam, The Netherlands.

Received: 8 January 2013 Accepted: 2 April 2013

Published: 25 April 2013

## References

1. Swaab DF: *Human Hypothalamus: Basic and Clinical Aspects, Part II*. Amsterdam: Elsevier; 2004.
2. Amir S, Robinson B, Ratovitski T, Rea MA, Stewart J, Simantov R: A role for serotonin in the circadian system revealed by the distribution of serotonin transporter and light-induced Fos immunoreactivity in the suprachiasmatic nucleus and intergeniculate leaflet. *Neuroscience* 1998, **84**:1059–1073.
3. Curzon G: Serotonin and appetite. *Ann N Y Acad Sci* 1990, **600**:521–530.
4. Horiuchi J, McDowall LM, Dampney RA: Differential control of cardiac and sympathetic vasomotor activity from the dorsomedial hypothalamus. *Clin Exp Pharmacol Physiol* 2006, **33**:1265–1268.
5. Jorgensen HS: Studies on the neuroendocrine role of serotonin. *Dan Med Bull* 2007, **54**:266–288.
6. Oberdorfer S, Saletu-Zyhlarz G, Saletu B: Effects of selective serotonin reuptake inhibitors on objective and subjective sleep quality. *Neuropsychobiology* 2000, **42**:69–81.
7. Ljubic-Thibal V, Morin A, Diksic M, Hamel E: Origin of the serotonergic innervation to the rat dorsolateral hypothalamus: retrograde transport of cholera toxin and upregulation of tryptophan hydroxylase mRNA expression following selective nerve terminals lesion. *Synapse* 1999, **32**:177–186.
8. Petrov T, Krukoff TL, Jhamandas JH: Chemically defined collateral projections from the pons to the central nucleus of the amygdala and hypothalamic paraventricular nucleus in the rat. *Cell Tissue Res* 1994, **277**:289–295.
9. Leibowitz SF, Alexander JT: Hypothalamic serotonin in control of eating behavior, meal size, and body weight. *Biol Psychiatry* 1998, **44**:851–864.
10. Sakaguchi T, Arase K, Fislser JS, Bray GA: Effect of a high-fat diet on firing rate of sympathetic nerves innervating brown adipose tissue in anesthetized rats. *Physiol Behav* 1989, **45**:1177–1182.
11. Rosenwasser AM: Functional neuroanatomy of sleep and circadian rhythms. *Brain Res Rev* 2009, **61**:281–306.
12. Borgers AJ, Romeijn N, Van SE, Fliers E, Alkemade A, Bisschop PH: Compression of the optic chiasm is associated with permanent shorter sleep duration in patients with pituitary insufficiency. *Clin Endocrinol (Oxf)* 2011, **75**:347–353.
13. Bray GA, Gallagher TF Jr: Manifestations of hypothalamic obesity in man: a comprehensive investigation of eight patients and a review of the literature. *Medicine (Baltimore)* 1975, **54**:301–330.
14. Martin JB, Riskind PN: Neurologic manifestations of hypothalamic disease. *Prog Brain Res* 1992, **93**:31–40.
15. Stahl: *Essential Psychopharmacology: Neuroscientific Basis and Practical Applications*. New York: Cambridge University Press; 2000.
16. Koch W, Schaaff N, Popperl G, Mulert C, Juckel G, Reicherzer M, Ehmer-von GC, Moller HJ, Hegerl U, Tatsch K, Pogarell O: [I-123] ADAM and SPECT in patients with borderline personality disorder and healthy control subjects. *J Psychiatry Neurosci* 2007, **32**:234–240.
17. Willeit M, Stastny J, Pirker W, Praschak-Rieder N, Neumeister A, Asenbaum S, Tauscher J, Fuchs K, Sieghart W, Hornik K, Aschauer HN, Brücke T, Kasper S: No evidence for *in vivo* regulation of midbrain serotonin transporter availability by serotonin transporter promoter gene polymorphism. *Biol Psychiatry* 2001, **50**:8–12.
18. Zitterl W, Aigner M, Stompe T, Zitterl-Eglseer K, Gutierrez-Lobos K, Schmidl-Mohl B, Wenzel T, Demal U, Zettinig G, Hornik K, Thau K: [<sup>123</sup>I]-beta-CIT SPECT imaging shows reduced thalamus-hypothalamus serotonin transporter availability in 24 drug-free obsessive-compulsive checkers. *Neuropsychopharmacology* 2007, **32**:1661–1668.
19. Zitterl W, Aigner M, Stompe T, Zitterl-Eglseer K, Gutierrez-Lobos K, Wenzel T, Zettinig G, Hornik K, Pirker W, Thau K: Changes in thalamus-hypothalamus serotonin transporter availability during clomipramine administration in patients with obsessive-compulsive disorder. *Neuropsychopharmacology* 2008, **33**:3126–3134.
20. Peterson TE, Shokouhi S: Advances in preclinical SPECT instrumentation. *J Nucl Med* 2012, **53**:841–844.
21. Kupers R, Frokjaer VG, Erritzoe D, Naert A, Budtz-Joergensen E, Nielsen FA, Kehlet H, Knudsen GM: Serotonin transporter binding in the hypothalamus correlates negatively with tonic heat pain ratings in healthy subjects: a [<sup>11</sup>C]DASB PET study. *NeuroImage* 2011, **54**:1336–1343.
22. Booij J, De JJ, De BK, Knol R, De Win MM, Van Eck-Smit BL: Quantification of striatal dopamine transporters with [<sup>123</sup>I]-FP-CIT SPECT is influenced by the selective serotonin reuptake inhibitor paroxetine: a double-blind, placebo-controlled, crossover study in healthy control subjects. *J Nucl Med* 2007, **48**:359–366.
23. Koopman KE, la Fleur SE, Fliers E, Serlie MJ, Booij J: Assessing the optimal time point for the measurement of extrastriatal serotonin transporter binding with [<sup>123</sup>I]-FP-CIT SPECT in healthy, male subjects. *J Nucl Med* 2012, **53**:1087–1090.
24. Booij J, Knol RJ, Reneman L, De BK, Janssen AG, Van Royen EA: Iodine-123 labelled nor-beta-CIT binds to the serotonin transporter *in vivo* as assessed by biodistribution studies in rats. *Eur J Nucl Med* 1998, **25**:1666–1669.
25. Booij J, Andringa G, Rijks LJ, Vermeulen RJ, De BK, Boer GJ, Janssen AG, Van Royen EA: [<sup>123</sup>I]FP-CIT binds to the dopamine transporter as assessed by biodistribution studies in rats and SPECT studies in MPTP-lesioned monkeys. *Synapse* 1997, **27**:183–190.
26. Lavalaye J, Knol RJ, De BK, Reneman L, Janssen AG, Booij J: [<sup>123</sup>I]FP-CIT binding in rat brain after acute and sub-chronic administration of dopaminergic medication. *Eur J Nucl Med* 2000, **27**:346–349.
27. Reneman L, Booij J, Habraken JB, De BK, Hatzidimitriou G, Den Heeten GJ, Ricaurte GA: Validity of [<sup>123</sup>I]beta-CIT SPECT in detecting MDMA-induced serotonergic neurotoxicity. *Synapse* 2002, **46**:199–205.
28. Staley JK, Basile M, Flynn DD, Mash DC: Visualizing dopamine and serotonin transporters in the human brain with the potent cocaine analogue [<sup>125</sup>I]RTI-55: *in vitro* binding and autoradiographic characterization. *J Neurochem* 1994, **62**:549–556.
29. Hesse B, Lindhardt TB, Acampa W, Anagnostopoulos C, Ballinger J, Bax JJ, Edenbrandt L, Flotats A, Germano G, Stopar TG, Franken P, Kelion A, Kjaer A,

- Le Guludec D, Ljungberg M, Maenhout AF, Marcassa C, Marving J, McKiddie F, Schaefer WM, Stegger L, Underwood R: **EANM/ESC guidelines for radionuclide imaging of cardiac function.** *Eur J Nucl Med Mol Imaging* 2008, **35**:851–885.
30. Manley PE, McKendrick K, McGillicuddy M, Chi SN, Kieran MW, Cohen LE, Kothare S, Michael SR, Goumnerova LC, Sun P, London W, Marcus KJ, Pomeroy SL, Ullrich NJ: **Sleep dysfunction in long term survivors of craniopharyngioma.** *J Neurooncol* 2012, **108**:543–549.
31. Booiij J, Busemann SE, Stabin MG, Janssen AG, De BK, Van Royen EA: **Human biodistribution and dosimetry of [<sup>123</sup>I]FP-CIT: a potent radioligand for imaging of dopamine transporters.** *Eur J Nucl Med* 1998, **25**:24–30.
32. Booiij J, Tissingh G, Boer GJ, Speelman JD, Stoof JC, Janssen AG, Wolters EC, van Royen EA: **[<sup>123</sup>I]FP-CIT SPECT shows a pronounced decline of striatal dopamine transporter labelling in early and advanced Parkinson's disease.** *J Neurol Neurosurg Psychiatry* 1997, **62**:133–140.
33. van Herk M, de Jaeger K, de Munck J, Hoogeman M, Meinders J, Ploeger L: **A delineation system for N modalities-software aspects [extended abstract].** In *13th ICCR: May 22–25 2000*. Heidelberg. New York: Springer; 2000:73.
34. Innis RB, Cunningham VJ, Delforge J, Fujita M, Gjedde A, Gunn RN, Holden J, Houle S, Huang SC, Ichise M, Iida H, Ito H, Kimura Y, Koeppe RA, Knudsen GM, Knuuti J, Lammertsma AA, Laruelle M, Logan J, Maguire RP, Mintun MA, Morris ED, Parsey R, Price JC, Slifstein M, Sossi V, Suhara T, Votaw JR, Wong DF, Carson RE: **Consensus nomenclature for in vivo imaging of reversibly binding radioligands.** *J Cereb Blood Flow Metab* 2007, **27**:1533–1539.
35. Laruelle M, Wallace E, Seibyl JP, Baldwin RM, Zea-Ponce Y, Zoghbi SS, Neumeier JL, Charney DS, Hoffer PB, Innis RB: **Graphical, kinetic, and equilibrium analyses of in vivo [<sup>123</sup>I] beta-CIT binding to dopamine transporters in healthy human subjects.** *J Cereb Blood Flow Metab* 1994, **14**:982–994.
36. Dahlstrom M, Ahonen A, Ebeling H, Torniaainen P, Heikkila J, Moilanen I: **Elevated hypothalamic/midbrain serotonin (monoamine) transporter availability in depressive drug-naive children and adolescents.** *Mol Psychiatry* 2000, **5**:514–522.
37. Anderson E, Haymaker W: **Breakthroughs in hypothalamic and pituitary research.** *Prog Brain Res* 1974, **41**:1–60.
38. Braak H, Braak E: **Anatomy of the human hypothalamus (chiasmatic and tuberal region).** *Prog Brain Res* 1992, **93**:3–14.
39. van Dyck CH, Malison RT, Seibyl JP, Laruelle M, Klumpp H, Zoghbi SS, Baldwin RM, Innis RB: **Age-related decline in central serotonin transporter availability with [(123)I]beta-CIT SPECT.** *Neurobiol Aging* 2000, **21**:497–501.
40. Chou YH, Yang BH, Chung MY, Chen SP, Su TP, Chen CC, Wang SJ: **Imaging the serotonin transporter using (123)I-ADAM in the human brain.** *Psychiatry Res* 2009, **172**:38–43.
41. van de Giessen E, Booiij J: **The SPECT tracer [<sup>123</sup>I]ADAM binds selectively to serotonin transporters: a double-blind, placebo-controlled study in healthy young men.** *Eur J Nucl Med Mol Imaging* 2010, **37**:1507–1511.
42. Kent JM, Coplan JD, Lombardo I, Hwang DR, Huang Y, Mawlawi O, Van Heertum RL, Slifstein M, Abi-Dargham A, Gorman JM, Laruelle M: **Occupancy of brain serotonin transporters during treatment with paroxetine in patients with social phobia: a positron emission tomography study with [<sup>11</sup>C]McN 5652.** *Psychopharmacology (Berl)* 2002, **164**:341–348.
43. Parsey RV, Kent JM, Oquendo MA, Richards MC, Prapat M, Cooper TB, Arango V, Mann JJ: **Acute occupancy of brain serotonin transporter by sertraline as measured by [<sup>11</sup>C]DASB and positron emission tomography.** *Biol Psychiatry* 2006, **59**:821–828.
44. Kish SJ, Furukawa Y, Chang LJ, Tong J, Ginovart N, Wilson A, Houle S, Meyer JH: **Regional distribution of serotonin transporter protein in postmortem human brain: is the cerebellum a SERT-free brain region?** *Nucl Med Biol* 2005, **32**:123–128.
45. Emiliano AB, Cruz T, Pannoni V, Fudge JL: **The interface of oxytocin-labeled cells and serotonin transporter-containing fibers in the primate hypothalamus: a substrate for SSRIs therapeutic effects?** *Neuropsychopharmacology* 2007, **32**:977–988.
46. Legutko R, Gannon RL: **Serotonin transporter localization in the hamster suprachiasmatic nucleus.** *Brain Res* 2001, **893**:77–83.
47. Moore RY, Speh JC: **Serotonin innervation of the primate suprachiasmatic nucleus.** *Brain Res* 2004, **1010**:169–173.
48. Biermasz NR, Joustra SD, Donga E, Pereira AM, Van DN, Van DM, Van der Klaauw AA, Corssmit EP, Lammers GJ, van Kralingen KW, van Dijk JG, Romijn JA: **Patients previously treated for nonfunctioning pituitary macroadenomas have disturbed sleep characteristics, circadian movement rhythm, and subjective sleep quality.** *J Clin Endocrinol Metab* 2011, **96**:1524–1532.
49. Dekkers OM, van der Klaauw AA, Pereira AM, Biermasz NR, Honkoop PJ, Roelfsema F, Smit JW, Romijn JA: **Quality of life is decreased after treatment for nonfunctioning pituitary macroadenoma.** *J Clin Endocrinol Metab* 2006, **91**:3364–3369.
50. Kendall-Taylor P, Jonsson PJ, Abs R, Erfurth EM, Koltowska-Haggstrom M, Price DA, Verhelst J: **The clinical, metabolic and endocrine features and the quality of life in adults with childhood-onset craniopharyngioma compared with adult-onset craniopharyngioma.** *Eur J Endocrinol* 2005, **152**:557–567.
51. Rosen T, Eden S, Larson G, Wilhelmsen L, Bengtsson BA: **Cardiovascular risk factors in adult patients with growth hormone deficiency.** *Acta Endocrinol (Copenh)* 1993, **129**:195–200.
52. Tiemensma J, Kaptein AA, Pereira AM, Smit JW, Romijn JA, Biermasz NR: **Coping strategies in patients after treatment for functioning or nonfunctioning pituitary adenomas.** *J Clin Endocrinol Metab* 2011, **96**:964–971.
53. van der Klaauw AA, Dekkers OM, Pereira AM, van Kralingen KW, Romijn JA: **Increased daytime somnolence despite normal sleep patterns in patients treated for nonfunctioning pituitary macroadenoma.** *J Clin Endocrinol Metab* 2007, **92**:3898–3903.
54. Van Someren EJ, Swart-Heikens J, Endert E, Bisschop PH, Swaab DF, Bakker PJ, Romijn JA, Fliers E: **Long-term effects of cranial irradiation for childhood malignancy on sleep in adulthood.** *Eur J Endocrinol* 2004, **150**:503–510.
55. Regal M, Paramo C, Sierra SM, Garcia-Mayor RV: **Prevalence and incidence of hypopituitarism in an adult Caucasian population in northwestern Spain.** *Clin Endocrinol (Oxf)* 2001, **55**:735–740.

doi:10.1186/2191-219X-3-34

**Cite this article as:** Borgers et al.: Imaging of serotonin transporters with [<sup>123</sup>I]FP-CIT SPECT in the human hypothalamus. *EJNMMI Research* 2013 3:34.

**Submit your manuscript to a SpringerOpen<sup>®</sup> journal and benefit from:**

- Convenient online submission
- Rigorous peer review
- Immediate publication on acceptance
- Open access: articles freely available online
- High visibility within the field
- Retaining the copyright to your article

Submit your next manuscript at ► [springeropen.com](http://springeropen.com)